clinical bulletin

OTSC[®] for hemostasis

OTSC[®] System

volume 3 | Hemostasis



the OTSC® System



OTSC® – the ultimate hemostasis device (one & done)

The clinical benefit of the OTSC® System has been proven within two multicenter studies:

OTSC® in first-line therapy significantly reduces re-bleeding risk and bleeding-associated mortality in upper gastrointestinal bleeding (UGIB) (FLETRock evaluation¹). Compared to Rockall's validated prediction, re-bleeding risk and bleeding-related mortality were significantly reduced from 53.2% to 21.4% ($p < 0.001$) and 27.9% to 10.9% ($p = 0.011$), respectively in high-risk Rockall score (score 8) patients treated with the OTSC®.

OTSC® significantly improves outcome of hemostasis in patients randomized to OTSC® or standard therapy (STING trial²). Successful hemostasis was achieved in 93.9% vs 57.6% ($p = 0.001$) of otherwise unsuccessfully treated patients, now receiving either OTSC® or injection plus other clips or thermal coagulation.

Overview of the OTSC® System

The OTSC® System is an innovative product used in flexible endoscopy for hemostasis, closure of acute and chronic lesions.

The OTSC® consists of a transparent applicator cap with a mounted Nitinol clip®, thread, thread retriever and handwheel for clip release. The set-up and application of the OTSC® System is simple and quick. The procedure combines the following benefits:

- Securing of large tissue volume
- Stable tissue capture and durable effect at the site of intervention with dynamic compression
- Simple and faster application than other techniques through „one & done“ placement



A current meta-analysis using a pooled-proportion analysis of published literature has shown clinical success rates of 87.5% in hemostasis, 81.4% in closure of acute lesions and 63% in closure of chronic lesions and fistulae³. Further details on clinical data of the OTSC® System can be found on pages 4 – 6 of this bulletin.

Properties and sizes of OTSC® application caps and clips

The OTSC® System is available in a variety of cap sizes and clip designs to provide secure hemostasis regardless of the anatomical situation and endoscope type. For hemostasis in the upper GI tract, the cap sizes (OTSC® versions) mini, 11 and 12 are used; the cap size 14 is usually used for colonoscopes.

The OTSC® application cap creates distance between the tip of the endoscope and the gastrointestinal wall. This distance provides visibility and allows the cap to enfold sufficient tissue, with the vessel in the center. With suction and flushing, the OTSC® cap can thereby support tissue cleansing and simplifies the visualization of the bleeding source. The different cap sizes (mini, 11, 12, & 14) correspond to maximum diameters of the endoscope you can use and allow appropriate cap selection based on the anatomical situation you are faced with. The new mini OTSC® System is designed for cases of difficult access and also fits on pediatric endoscopes.

OTSC® version		mini	11	12	14
Endoscope diameter Ø [mm]		8.5 – 9.8	8.5 – 11	10.5 – 12	11.5 – 14
Depth of cap	3 mm	mini / 3a mini / 3t	11 / 3a 11 / 3t	12 / 3a 12 / 3t	14 / 3a 14 / 3t
	6 mm		11 / 6a 11 / 6t	12 / 6a 12 / 6t 12 / 6gc	14 / 6a 14 / 6t
Max. outer diameter Ø [mm]		14.6	16.5	17.5	21

There are two cap depths, shallow (3 mm) vs deep (6 mm). The shallow cap provides unrestricted endoscopic visibility and maneuverability and is ideal for small lesions or thin tissue areas. The deeper cap enables the user to retract and clip a larger amount of tissue.

There are three different shapes of clip teeth: a, t, gc.

type a



The "a clip" with round teeth is used if blunt compression of the tissue is intended.

type t



The "t clip" has spikes at the end of the teeth and is used if additional anchoring of the clip is intended, e.g. in hard / fibrotic tissue.

type gc



The "gc (gastric closure) clip" has elongated spikes and teeth and is only suitable for the treatment of perforations and lesions in the gastric wall.

The space between the clip teeth enables micro perfusion of the tissue in situ and therefore avoids necrosis and promotes healing. All clips have identical tissue compression capabilities.

| application technique

Practical hemostasis with the OTSC® System

Suction technique

In most GI bleeding situations, tissue can be mobilized and securely pulled inside the application cap by simply applying endoscopic suction. Once the target tissue is captured inside the cap, hemostasis is achieved by turning the handwheel to release the OTSC® clip around the captured tissue.



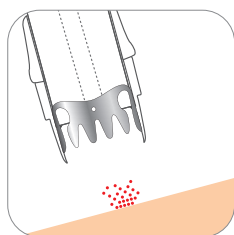

Target lesion with OTSC® System



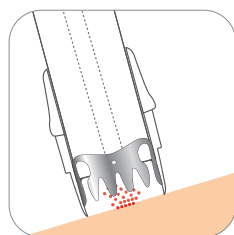

Bring OTSC® cap in contact with tissue



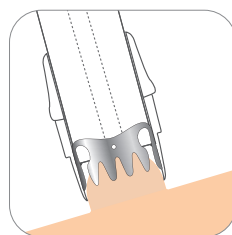

Suction target tissue into the cap



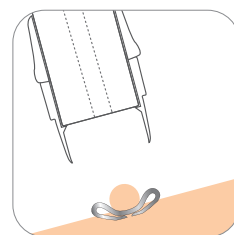

Apply OTSC® clip by turning the hand wheel

Anchor technique

In cases of fibrotic or hard tissue (e.g. callous ulcers) or tangential application, the OTSC® Anchor can be valuable in precisely aligning target tissue with the cap opening and keeping it fixed during clip release. It may not always be possible to manipulate fibrotic tissue fully inside the cap. However, it is sufficient to pull the tissue firmly to the rim of the cap with the OTSC® Anchor, then apply the clip. The clip „jumps“ slightly forward upon release and grasps the tissue in front of the cap.



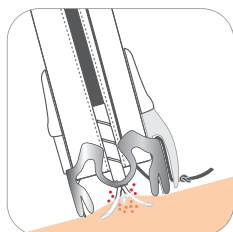

Position OTSC® Anchor and fix tissue; align the OTSC® cap to the lesion by pulling the anchor and advancing the endoscope



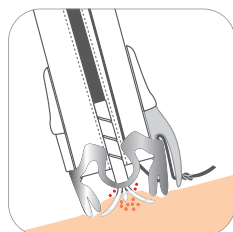

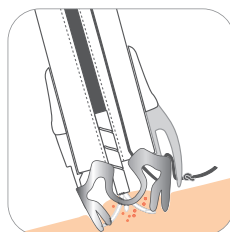

Mobilize the tip of the OTSC® Anchor shaft into cap; anchor spikes may remain external; release clip



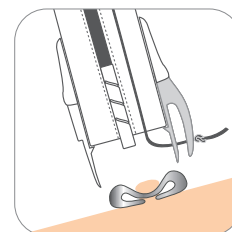

After clip application detach the OTSC® Anchor from the tissue

The OTSC® Anchor is available in two sizes, as shown below. The OTSC® Anchor 220tt (thin tissue) has shorter prongs and is designed specifically for use in areas of the gastrointestinal tract where tissue is anatomically thinner, such as the colon and duodenum.

OTSC® Anchor 165



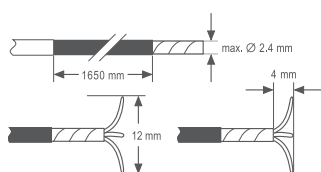

OTSC® Anchor 220tt



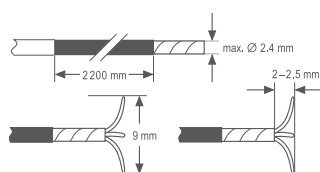

| case examples

Hemostatic clip placement

Hemorrhage



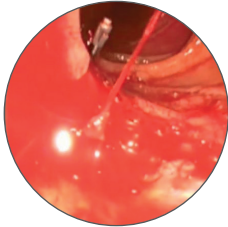

Treatment result



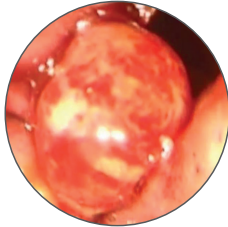

Peptic duodenal ulcer: spurting arterial bleeding

The images show OTSC® treatment of a spurting arterial bleeding (Forrest Ia) from a duodenal ulcer.

Source: Prof. Dr. P. Chiu, Department of Surgery, Prince of Wales Hospital, Hong Kong SAR, China

Ulcer Dieulafoy: oozing bleeding

A 70-year-old female patient was hospitalized for bronchopulmonary infection. The patient was under warfarin therapy (for recurrent deep vein thrombosis) and developed hematemesis (Hb 11.6 g/dl, INR 1.46). Upper GI endoscopy revealed an oozing bleeding from a Dieulafoy's lesion in the gastric antrum. Hemostasis was achieved successfully with an OTSC® clip. Control endoscopy was done one day later.

Source: Prof. Dr. K. Caca & Dr. A. Schmidt, Department of Internal Medicine, Ludwigsburg Hospital, Ludwigsburg, Germany

Peptic duodenal ulcer: Forrest Ib bleeding

The images show OTSC® treatment of an oozing ulcer bleeding with large vessel in the duodenum.

Source: Dr. M. Manno & Dr. P. Soriani, UOSD Endoscopia Digestiva Area Nord, Azienda USL di Modena, Italy

Postoperative colonic anastomotic bleeding

Endoscopy of a 50-year-old male patient revealed anastomotic bleeding from the area of the stapling line after laparoscopic sigmoid resection. The bleeding lesion was pulled into the OTSC® cap (type 12/6t) by gentle suction. The clip was released and immediate hemostasis was achieved.

Source: Dr. T. Kratt, Department of Surgery, University Hospital Tübingen, Germany

Follow-up

Once an OTSC® clip is successfully deployed it will stay in situ for several weeks to several months, always depending on the amount and texture of the tissue secured. The OTSC® clip will leave the GI tract in the majority of cases. Occasionally, it may be overgrown by mucosa and stay as long-term implant which is no problem because of its design and biocompatibility.

The OTSC® clip is MR conditional. Therefore, a patient can be scanned safely in an MRI system after OTSC® clip placement under the following conditions: a) static magnetic field of 3 Tesla or less, b) maximum spatial gradient magnetic field of 4,000-gauss/cm (40-T/m). For further details, please refer to the instructions for use. In rare cases in which a clip removal is necessary, e.g. local complication or misplacement, the OTSC® can be easily removed with the Ovesco remOVE System. This gives you the option to reverse or repeat the procedure.

OTSC® is superior to other techniques in GI hemostasis

Recent study results show that the OTSC® System is particularly suitable for hemostasis.

Meta-analysis

The clinical efficacy of OTSC® has been documented in a range of peer-reviewed scientific publications over many years. A systematic literature review and meta-analysis has now confirmed this again³.

This current meta-analysis included in total 20 clinical studies involving hemostasis by OTSC® clip application. 457 articles were screened and reviewed; 20 met the criteria to be included in the analysis covering 510 patient cases. There was one randomized-controlled trial (STING²) as well as one quasi-controlled multicentric study (FLETRock¹), which are summarized in more detail below. Both controlled studies evaluated the hemostatic use of the OTSC® System. The results of this pooled proportion analysis showed high technical success (93 %) and clinical success (87.5 %). Re-bleeding occurred in 8.3 % (Table 1).

Table 1: Clinical efficacy of the Over-The-Scope-Clip System in the treatment of GI bleeding and GI wall defects: meta-analysis of PMCF data (Weiland et al., 2019).

Outcome	Pooled Proportion (95 % CI)
Technical success	93.0 % (90.2 %–95.4 %)
Clinical success	87.5 % (80.5 %–93.2 %)
Re-bleeding	8.3 % (5.2 %–12.1 %)

FLETRock

The FLETRock evaluation showed that first-line treatment of upper GI hemorrhage with the OTSC® clip significantly reduced the probability of re-bleeding and re-bleeding-associated mortality compared to the state of the art, represented by the validated prognostic Rockall score¹.

The study evaluated mortality, re-bleeding and re-bleeding-associated mortality of patients, in whom the OTSC® clip was used as a first-line endoscopic treatment (FLET) of non-variceal upper GI bleeding. In total, 118 patients (median age of 73.5 years) were included in the multicenter evaluation and categorized into three risk groups: low risk (Rockall risk category ≤3), moderate risk (Rockall risk category 4–7) and high risk (Rockall risk category ≥8). The median Rockall score of the patient cohort was 7. Using Fisher's Exact Test, the event rates (re-bleeding, mortality after re-bleeding and mortality) observed per risk group were compared to predicted event rates (Rockall cohort). The results (Table 2) showed that treatment with the OTSC® clip significantly reduced the probability of re-bleeding or continued bleeding from 24.0 to 4.9 % in the moderate risk group as well as from 53.2 to 21.4 % in the high risk group ($p < 0.001$). Mortality after re-bleeding was significantly reduced from 27.9 to 10.9 % in the high-risk group ($p < 0.011$). Regarding overall mortality there was no significant difference, but a strong trend that OTSC® is more effective than former standard techniques.

Table 2: Multicenter evaluation of first-line endoscopic treatment with the OTSC® in acute non-variceal upper gastrointestinal bleeding and comparison with the Rockall cohort: the FLETRock study (Wedi et al., 2018).

	Predicted probability of re-bleeding (Rockall)	Observed re-bleeding		
	%	% [95 % CI]	n/N	p value
Risk-group ≤3	7.0	33 [0–71.0]	1/3	n.a.
Risk-group 4–7	24.0	4.9 [1.0–13.7]	3/61	<0.001
Risk-group 8+	53.2	21.4 [11.6–34.4]	12/56	<0.001
	Predicted probability of mortality after re-bleeding (Rockall)	Observed mortality after re-bleeding		
	%	% [95 % CI]	n/N	p value
Risk-group ≤3	0.4	0 [0–70.8]	0/3	n.a.
Risk-group 4–7	7.3	1.7 [0.1–9.0]	1/60	0.121
Risk-group 8+	27.9	10.9 [4.1–22.2]	6/55	<0.011

The high quality of the FLETRock evaluation was honored by the German Society for Digestive and Metabolic Diseases (DGVS). Dr. Edris Wedi, main author of FLETRock, received the DGVS Endoscopy Research Award in Munich, 2018.

STING

The randomized controlled STING trial has established that OTSC® clipping is superior to former standard techniques in the treatment of severe recurrent upper GI bleeding².

The prospective multicenter STING trial determined whether treatment with OTSC® is more effective than standard therapy for patients with recurrent peptic ulcer bleeding. The study included nine academic referral centers. 66 patients (adult patients with recurrent peptic ulcer bleeding following initially successful hemostasis) were randomly assigned to groups (1:1) for hemostasis with either OTSC® or standard therapy. Standard therapy was defined as hemostasis with TTSC (through the scope clips, n=31) or thermal therapy (n=2) plus injection with diluted adrenalin. The primary endpoint was further bleeding (a composite endpoint of a persistent bleeding despite endoscopic therapy according to the protocol or recurrent bleeding within 7 days after successful hemostasis). In case of further bleeding, patients were allowed to cross over to OTSC® treatment. The results of the STING trial (Table 3) showed that treatment with OTSC® leads to significantly higher technical success (successful hemostasis according to protocol) than standard therapy (93.9% vs 57.6%; p=0.001). In addition, OTSC® provided significantly higher clinical success (no persistent bleeding, no recurrent bleeding) compared to standard therapy (84.8% vs 42.4%; p=0.001).

Table 3: Over the Scope Clips Are More Effective Than Standard Endoscopic Therapy for Patients With Recurrent Bleeding of Peptic Ulcers (Schmidt et al., 2018).

	Standard therapy (n=33)	OTSC® (n=33)	p value
Number of clips, median [range]	2 [1–8]	1 [1–2]	0.02
Use of thermal therapy, n (%)	2 (6.1)	0 (0)	0.492
Technical success*, n (%)	19 (57.6)	31 (93.9)	0.001
Technical failure, n (%)	14 (42.4)	2 (6.1)	0.001
Recurrent bleeding, n (%) [95 % CI]	5 (16.1) [3.2–16.1]	3 (9.1) [0–18.1]	0.468
Clinical success **, n (%)	14 (42.4)	28 (84.8)	0.001
Hospital mortality, n (%)	1 (3.0)	3 (9.1)	0.613
Total mortality, n (%)	2 (6.3)	4 (12.1)	0.672

*Defined as successful hemostasis according to protocol

**Defined as no persistent bleeding, no recurrent bleeding

For their outstanding work, the authors of the prospective randomized STING trial (Schmidt et al.) were awarded with the DGE-BV Prize at the Conference of the German Society for Endoscopy and Imaging Procedures 2017.

Large multicenter trial

Analysis of 286 consecutive patient cases showed that OTSC® placement is an effective first-line treatment for endoscopic hemostasis in high-risk patients and/or lesions in both upper and lower GI tract⁴.

In the multicenter study, prospectively collected data of patients with UGIB (n=214) and LGIB (n=72), who received OTSC® therapy at the participating sites, was evaluated. Hemostasis was performed with OTSC® as first-line endoscopic treatment in all cases. In total, 11 tertiary endoscopic referral centers took part in the study. The clinically relevant outcomes following hemostasis with OTSC® were evaluated. Technical success was defined as correct deployment of the device on the bleeding lesion and primary hemostasis as stopping of bleeding without additional endoscopic treatments. The results of Manta et al. (Table 4) showed that correct positioning of OTSC® was successful in 280 cases (technical success rate: 97.9%; 95 % CI=96.2–99.6). In 270 patients, primary hemostasis was achieved with successful OTSC® deployment (primary hemostasis: 96.4%; 95 % CI=94.2–98.6). The median length of hospital stay was four days.

Table 4: First-line endoscopic treatment with over-the-scope clips in patients with either upper or lower gastrointestinal bleeding: a multicenter study (Manta et al., 2018).

	Total (n=286)	UGIB (n=214)	LGIB (n=72)
Technical success (%)	280 (97.9)	280 (97.2)	72 (100)
Primary hemostasis (%)*	270 (96.4)	202 (97.1)	68 (94.4)
Early re-bleeding (%)**	12 (4.4)	9 (4.5)	3 (4.4)
Post treatment blood transfusion (%)	14 (4.9)	8 (3.7)	6 (8.3)
Hospital stay, median [range]; days	4 [3–11]	4 [2–10]	4 [3–11]
Mortality (%)	5 (1.9)	4 (2)	1 (1.5)

UGIB, upper gastrointestinal bleeding; LGIB, lower gastrointestinal bleeding

*Calculated in 280 patients who achieved technical success

**Calculated in 270 patients who achieved primary hemostasis

clinical evidence

Cost effectiveness analysis

Study proves cost effectiveness of OTSC® for hemostasis in comparison to former standard therapy⁵.

Using the clinical data of the recent randomized controlled STING trial², Küllmer et al. analyzed the cost effectiveness of the OTSC® System for hemostasis and compared it with the former standard therapy (conventional through-the-scope endoclips or thermal coagulation plus injection). For analysis, the cost effectiveness parameters ACER (Average Cost Effectiveness Ratio; costs that incur in order to reach a clinically successful treatment result) and ICER (Incremental Cost Effectiveness Ratio; difference in costs of two different interventions divided by the difference in clinical outcome) were calculated from the perspective of the health care provider. The results of the analysis (Table 5) showed that ACER of the OTSC® therapy is 50 % less than ACER of the former standard therapy, for overall treatment of a patient as well as for hemostasis alone: 15,066.26 € vs 30,721.58 € and 2,311.52 € vs 4,952.90 €). ICER for the overall treatment is -589.06 € and for the hemostasis alone to -329.86 €, i.e. use of the OTSC® does not incur additional costs but actually reduces the costs compared to the former standard therapy. This cost benefit results from the avoidance of follow-up costs for treatment of further re-bleeding.

Table 5: OTSC vs standard therapy of recurrent ulcer bleeding: a cost effectiveness analysis (Küllmer et al., 2018).

	ACER* overall treatment	ACER* hemostasis	ICER** overall treatment	ICER** hemostasis
Former standard therapy	30,721.58 €	4,952.90 €	-589.06 €	-329.86 €
OTSC® therapy	15,066.26 €	2,311.52 €		



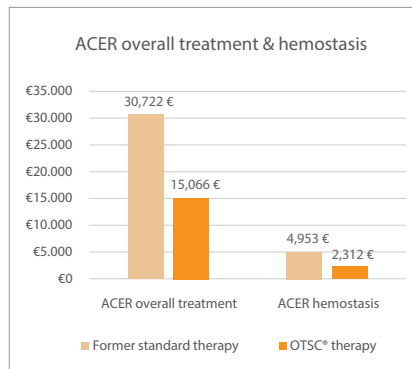

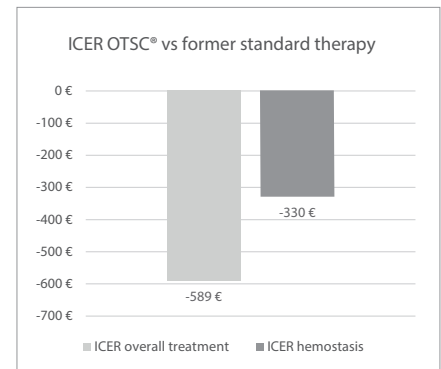

*Average Cost Effectiveness Ratio (ACER): average costs (in euro) per successful hemostasis (without re-bleeding)

**Incremental Cost Effectiveness Ratio (ICER): average incremental costs (in euro) associated with the additional therapeutic effect of the OTSC® (successful hemostasis without re-bleeding)

The data of Küllmer et al. demonstrate that the clinically superior OTSC® treatment is also cost-effective and even cost-reducing.

summary of clinical data

OTSC® consistently shows clinical benefit and is superior to standard techniques in GI hemostasis

Treatment with OTSC® shows higher success rates than former standard therapy. As first-line procedure for UGIB, OTSC® prevents re-bleeding and reduces mortality.

- Patients with a Rockall score of 6 or more (higher age, comorbidities) or under anticoagulation therapy have a significantly increased risk of a complicated clinical course in GI bleeding.
- The clinical success rates of OTSC® in hemostasis are significantly superior to standard therapy (STING trial²).
- As first-line therapy, OTSC® significantly reduces re-bleeding rates and associated mortality (FLETRock evaluation¹).
- OTSC® is easy to set up and deploy and shortens time-to-hemostasis compared to other conventional clipping⁶.
- OTSC® clipping is a cost-saving procedure (cost effectiveness analysis⁵).

» OTSC® provides a clinically relevant benefit for patients with bleeding which is scientifically proven.

OTSC® System
saving lives

references

Citations of this bulletin

1. Wedi E, Fischer A, Hochberger J, Jung C, Orkut S, Richter-Schrag HJ. Multi-center evaluation of first-line endoscopic treatment with the OTSC® in acute non-variceal upper gastrointestinal bleeding and comparison with the Rock all cohort: the FLETRock study. *Surg Endosc*. 2018 Jan;32(1):307-314. doi: 10.1007/s00464-017-5678-7. Epub 2017 Jun 27.
2. Schmidt A, Gölder S, Goetz M, Meining A, Lau J, von Delius S, Escher M, Hoffmann A, Wiest R, Messmann H, Kratt T, Walter B, Bettinger D, Caca K. Over the Scope Clips Are More Effective Than Standard Endoscopic Therapy for Patients With Recurrent Bleeding of Peptic Ulcers. *Gastroenterology*. 2018 Sep;155(3):674-686.e6. doi: 10.1053/j.gastro.2018.05.037. Epub 2018 May 24.
3. Weiland T, Rohrer S, Scillingmidt A, Wedi E, Bauerfeind P, Caca K, Khashab MA, Hochberger J, Baur F, Gottwald T, Schurr MO. Clinical efficacy of the Over-The-Scope-Clip System in the treatment of GI bleeding and GI wall defects: meta-analysis of PMCF data. *Minim Invasive Ther Allied Technol*. 2019 (in press).
4. Manta R, Mangiafico S, Zullo A, Bertani H, Caruso A, Grande G, Zito FP, Mangia-villano B, Pasquale L, Parodi A, Germana B, Bassotti G, Monica F, Zilli M, Pisani A, Mutignani M, Conigliaro R, Galloro G. First-line endoscopic treatment with over-the-scope clips in patients with either upper or lower gastrointestinal bleeding: a multicenter study. *Endosc Int Open*. 2018 Nov;6(11):E1317-E1321. doi: 10.1055/a-0746-8435.
5. Küllmer A, Behn J, Glaser N, Thimme R, Caca K, Schmidt A. KV 470 OTSC- vs Standard-Therapie der Rezidiv-Ulkusblutung: eine Kosteneffektivitäts-Analyse. Oral presentation at the DGVS 2018, Munich.
6. Kato M, Jung Y, Gromski MA, Chuttani R, Matthes K. Prospective, randomized comparison of 3 different hemoclips for the treatment of acute upper GI hemorrhage in an established experimental setting. *Gastrointest Endosc*. 2012 Jan;75(1):3-10. doi: 10.1016/j.gie.2011.11.003.

Further reading

7. Kobara H, Mori H, Nishiyama N, Fujihara S, Okano K, Suzuki Y, Masaki T. Over-the-Scope Clip System: A review of 1517 cases over 9 years. *J Gastroenterol Hepatol*. 2019 Jan;34(1):22-30. doi: 10.1111/jgh.14402. Epub 2018 Aug 16.
 8. Tran P, Carroll J, Barth BA, Channabasappa N, Troendle DM. Over the Scope Clips for Treatment of Acute Non-Variceal Gastrointestinal Bleeding in Children is Safe and Effective. *J Pediatr Gastroenterol Nutr*. 2018 Oct;67(4):458-463. doi: 10.1097/MPG.0000000000002067.
 9. Asokkumar R, Soetikno R, Sanchez-Yague A, Kim Wei L, Salazar E, Ngu JH. Use of over-the-scope-clip (OTSC) improves outcomes of high-risk adverse outcome (HR-AO) non-variceal upper gastrointestinal bleeding (NVUGIB). *Endosc Int Open*. 2018 Jul;6(7):E789-E796. doi: 10.1055/a-0614-2390. Epub 2018 Jul 4.
 10. Martínez-Alcalá A, Mönkemüller K. Emerging Endoscopic Treatments for Non-variceal Upper Gastrointestinal Hemorrhage. *Gastrointest Endosc Clin N Am*. 2018 Jul;28(3):307-320. doi: 10.1016/j.giec.2018.02.004. Epub 2018 Apr 12.
 11. Raimundo Fernandes S, Lopes J, Isabel Valente A. Duodenal Diverticular Bleeding Managed Using an Over-the-Scope Clip. *Clin Gastroenterol Hepatol*. 2018 Mar;16(3):A36. doi: 10.1016/j.cgh.2017.05.040. Epub 2017 Jun 7.
 12. Cahyadi O, Caca K, Schmidt A. Over-the-scope clip is an effective therapy for postbanding ulcer bleeding after initially successful transjugular intrahepatic portosystemic shunt therapy. *Endoscopy*. 2017 Oct;49(10):E258-E259. doi: 10.1055/s-0043-115890. Epub 2017 Jul 31.
 13. Brandler J, Baruah A, Zeb M, Mehfooz A, Pophali P, Wong Kee Song L, AbuDayyeh B, Gostout C, Mara K, Dierkhising R, Buttar N. Efficacy of Over-the-Scope Clips in Management of High-Risk Gastrointestinal Bleeding. *Clin Gastroenterol Hepatol*. 2018 May;16(5):690-696.e1. doi: 10.1016/j.cgh.2017.07.020. Epub 2017 Jul 26.
 14. Robles-Medrand C, Puga-Tejada M, Ospina J, Valero M, Pitanga Lukashok H. Over-the-scope clip in the management of fibrotic esophageal variceal bleeding (with video). *Endosc*. 2017 Oct;86(4):732-733. doi: 10.1016/j.gie.2017.04.027. Epub 2017 Apr 29.
 15. Lamberts R, Koch A, Binner C, Zachäus M, Kniggel, Bernhardt M, Halm U. Use of over-the-scope clips (OTSC) for hemostasis in gastro-intestinal bleeding in patients under antithrombotic therapy. *Endosc Int Open*. 2017 May;5(5):E324-E330. doi: 10.1055/s-0043-104860.
 16. Prosst RL, Kratt T. A randomized comparative trial of OTSC and Padlock for upper GI hemostasis in a standardized experimental setting. *Minim Invasive Ther Allied Technol*. 2017 Apr;26(2):65-70. doi: 10.1080/13645706.2017.1291523. Epub 2017 Feb 24. PubMed PMID: 28350273.
 17. Schmidt A, Caca K. Therapie der nicht-varikösen oberen gastrointestinalen Blutung. *Falk Gastro-kolleg* 3/2017.
 18. Ovesco Endoscopy AG. Superiority of the OTSC® System in the treatment of upper GI bleeding. DGE-BV 2017 Symposium report.*
- * Videos, presentations, interviews and the report of the DGE-BV 2017 Symposium can be found on the Ovesco website (www.ovesco.com).
- Use the attached QR code for detailed information on the symposium and to see further clinical cases (videos) on hemostasis with the OTSC® System.



Educational scope:

In this booklet we offer information for health care professionals as an educational tool and in good faith. This information is offered without warranty of any kind although it has been thoroughly reviewed and is considered to be useful and precise at the time of publication. The authors and manufacturers shall not be held responsible for any loss or damage arising from its use. We refer to the instructions for use coming with each device containing valid directives.

Other clinical buelltins

- OTSC® System for Bariatric Surgery (Vol. 1)
- OTSC® Proctology in Anorectal Fistula (Vol. 2)



Ovesco Endoscopy AG
Friedrich-Miescher-Strasse 9
72076 Tuebingen
Germany

Phone + 49 (0) 70 71.96 528-160
Fax + 49 (0) 70 71.96 528-260
E-mail service@ovesco.com

www.ovesco.com

Ovesco Endoscopy USA, Inc.
120 Quade Drive
Cary, NC 27513
U.S.A.

Phone +1 919 651 9449
Fax +1 408 608 2077
E-mail customerservice@ovesco-usa.com